

Neurosurgical implications of allergic fungal sinusitis

JAMES K. LIU, M.D., STEVEN D. SCHAEFER, M.D., AUGUSTINE L. MOSCATELLO, M.D.,
AND WILLIAM T. COULDWELL, M.D., PH.D.

*Department of Neurosurgery, University of Utah School of Medicine, Salt Lake City, Utah; and
Department of Otolaryngology, New York Eye and Ear Infirmary, New York Medical College,
Valhalla and New York, New York*

Object. Allergic fungal sinusitis (AFS) is a form of paranasal mycosis that often involves bone destruction and extension into the orbit and anterior skull base. Treatment consists of surgical extirpation and a course of corticosteroids. Despite frequent intracranial involvement, AFS is rarely reported in the neurosurgical literature.

Methods. The records of 21 patients with the histological diagnosis of AFS were reviewed. The histological diagnosis was based on findings of branching septated fungi interspersed with eosinophilic mucin and Charcot–Leyden crystals without fungal invasion of soft tissue.

The average age of the 21 patients in this study was 25 years (range 9–46) and the male/female ratio was 3.75:1. All patients were immunocompetent. All had a history of chronic sinusitis and imaging findings of expansile disease involving multiple sinuses. Fifteen patients had nasal polyposis, eight had erosion of bone, which was observed on computerized tomography (CT) scans, eight had disease extending intracranially, and six had disease that involved the lamina papyracea. All patients underwent transnasal and/or transmaxillary endoscopic approaches for debridement and irrigation, six underwent orbital decompression, and three underwent a bifrontal craniotomy for removal of intracranial extradural disease. No patient had a cerebrospinal fluid leak. Postoperatively, one patient was treated with amphotericin B and the other 20 were treated with a short course of corticosteroids. The follow-up period ranged from 2 to 19 years.

Conclusions. Allergic fungal sinusitis is a unique form of fungal disease that may mimic anterior skull base and paranasal sinus tumors. A cranial base team approach of neurosurgeons and otolaryngologists is recommended. Most cases can be successfully managed with transnasal and/or transmaxillary endoscopic techniques. A craniotomy is rarely indicated unless there is the suspicion of dural invasion or extensive intracranial and/or intraorbital involvement that is inaccessible from below.

KEY WORDS • allergic fungal sinusitis • anterior skull base • endoscope • paranasal sinus

ALLERGIC fungal sinusitis is a disease of the paranasal sinuses that is most commonly managed by otolaryngologists. Although there is still some debate regarding its exact pathogenesis, AFS is typically characterized by an immune hypersensitivity reaction to fungal antigens that produces allergic mucin, which accumulates within the paranasal sinuses.³⁰ Over time the mucin mass expands and can potentially erode through bone into the intracranial or intraorbital cavities, often mimicking malignant skull base tumors. Neurosurgeons usually encounter patients with AFS at this stage of the disease. If not diagnosed properly, AFS may be easily mistaken for malignancy or invasive fungal disease, which could potentially lead to its overly aggressive treatment.²⁴ Because AFS is a noninvasive disease, the allergic fungal mucin can be surgically removed while leaving the mucosal lining intact, obviating radical resection or potentially toxic antifungal therapy. We present our surgical experience of 21 patients with

AFS. The clinical presentation of the disease as well as its pathogenesis, neuroimaging features, histopathological characteristics, and surgical management are reviewed.

Clinical Material and Methods

Patient Population

A retrospective analysis was performed in 21 patients who underwent resection of pathologically verified AFS. The histological diagnosis was based on evidence of branching septated fungi interspersed with eosinophilic mucin and Charcot–Leyden crystals without fungal invasion of soft tissue. Patient charts, operative reports, pathology reports, microbiological studies, and radiographs were reviewed. On neuroimaging studies, the lesions were classified as having paranasal sinus, intracranial, and/or intraorbital extension.

Surgical Management

The patients were treated by a multidisciplinary cranial base team composed of neurosurgeons and otolaryngologists. All patients underwent minimally invasive transnasal

Abbreviations used in this paper: AFS = allergic fungal sinusitis; CSF = cerebrospinal fluid; CT = computerized tomography; EMRS = eosinophilic mucin rhinosinusitis; Ig = immunoglobulin; MR = magnetic resonance.

TABLE 1
Surgical treatment of 21 patients with AFS*

Case No.	Age (yrs), Sex	Presentation	Location	Abx	Genus of Organism	Type of Surgery	Follow Up (yrs)
1	30, M	sinusitis, polyps, proptosis, diplopia	PNS, IC, IO	no	<i>Aspergillus</i>	craniotomy/endoscopic	2
2	33, F	sinusitis, nasal obstruction, polyps, proptosis	PNS, IC, IO	no	<i>Bipolaris</i>	craniotomy/endoscopic	4
3	33, M	sinusitis, nasal obstruction, polyps	PNS, IC, IO	no	<i>Bipolaris</i>	craniotomy/endoscopic	2
4	42, M	sinusitis, nasal obstruction, polyps	PNS, IC	no	<i>Bipolaris</i>	endoscopic	3
5	46, F	sinusitis, nasal obstruction, polyps	PNS, IC	no	<i>Bipolaris</i>	endoscopic	2
6	25, F	sinusitis, nasal obstruction, polyps	PNS, IC	no	<i>Bipolaris</i>	endoscopic	3
7	31, F	sinusitis, polyps, nasopharyngeal mass	PNS, IC	yes	<i>Dreschlera</i>	endoscopic	19
8	16, M	sinusitis, proptosis	PNS, IO	no	<i>Dreschlera</i>	endoscopic	10
9	24, M	sinusitis, polyps	PNS	no	<i>Dreschlera</i>	endoscopic	12
10	31, M	sinusitis, polyps	PNS	no	<i>Exserohilum</i>	endoscopic	13
11	29, M	sinusitis, polyps	PNS	no	<i>Alternaria</i>	endoscopic	11
12	32, F	sinusitis, polyps	PNS	no	<i>Helminthosporium</i>	endoscopic	10
13	9, M	sinusitis	PNS	no	<i>Bipolaris</i>	endoscopic	12
14	10, F	sinusitis	PNS	no	<i>Bipolaris</i>	endoscopic	10
15	12, M	sinusitis, polyps, proptosis	PNS, IC, IO	no	<i>Bipolaris</i>	endoscopic	13
16	16, M	sinusitis, nasal obstruction, proptosis	PNS, IO	no	<i>Bipolaris</i>	endoscopic	11
17	16, M	sinusitis, polyps	PNS	no	<i>Bipolaris</i>	endoscopic	11
18	16, M	sinusitis, polyps	PNS	no	<i>Bipolaris</i>	endoscopic	12
19	18, M	sinusitis, polyps	PNS	no	<i>Bipolaris</i>	endoscopic	11
20	29, M	sinusitis, polyps	PNS	no	<i>Curvularia</i>	endoscopic	11
21	30, M	sinusitis	PNS	no	<i>Curvularia</i>	endoscopic	11

* Abx = antibiotics; PNS = paranasal sinus; IC = intracranial; IO = intraorbital.

endoscopic resections and some of them underwent direct transmaxillary (Caldwell–Luc) endoscopic resections. The transmaxillary approaches were performed through a sublabial maxillotomy. If indicated, a bifrontal transbasal approach was performed to remove intracranial and/or intraorbital disease. None of the patients underwent a traditional craniofacial resection (bifrontal craniotomy combined with a Weber–Fergusson transfacial approach). Among the patients in whom intracranial disease was removed, the anterior skull base was reconstructed with a vascularized pericranial flap and a fat and fascia lata graft. Temporary lumbar drainage was used in these cases.

Results

Clinical characteristics of the patients are listed in Table 1. The mean age of the patients at presentation was 25 years (range 9–46 years). There were 15 male and six female patients. The most common presentation of the disease was sinusitis (100% of patients), which was associated with nasal polyps (76% of patients), nasal obstruction (29% of patients), and/or proptosis (24% of patients). On neuroimaging studies, all patients were found to have fungal disease in their paranasal sinuses (Figs. 1 and 2). In eight patients the disease extended intracranially and in six it extended intraorbitally. All intracranial fungal diseases were entirely extradural without evidence of dural invasion.

All patients underwent endoscopic resection of fungal

debris, which was performed using a transnasal and/or a transmaxillary approach. Eighteen patients (86%) underwent endoscopic treatment alone without the need for a craniotomy. In five of these patients there was intracranial disease, which was adequately treated with an endoscopic resection. Three patients (14%) required an additional bifrontal craniotomy to remove intracranial and intraorbital disease, which was inaccessible from below. Two of these patients, in whom the disease involved the superior orbit resulting in proptosis, underwent orbital decompression through the transcranial approach (Fig. 1). Cranial base reconstruction was performed in the three patients who underwent a bifrontal craniotomy; this was accomplished using a fat and fascia lata graft supplemented by a vascularized pericranial flap. There were no postoperative CSF leaks.

All intraoperative fungal specimens were sent for microbiological analysis. The most common organism that was cultured was from the *Bipolaris* genus (57%) followed by those from the *Dreschlera* (14%) and *Curvularia* genera (10%). In all patients there was an elevated serum level of IgE. Only one patient received antifungal therapy. All patients remained free from disease after a mean follow-up period of 9 years (range 2–19 years).

Illustrative Cases

Case 1

This 30-year-old man presented with chronic sinusitis,

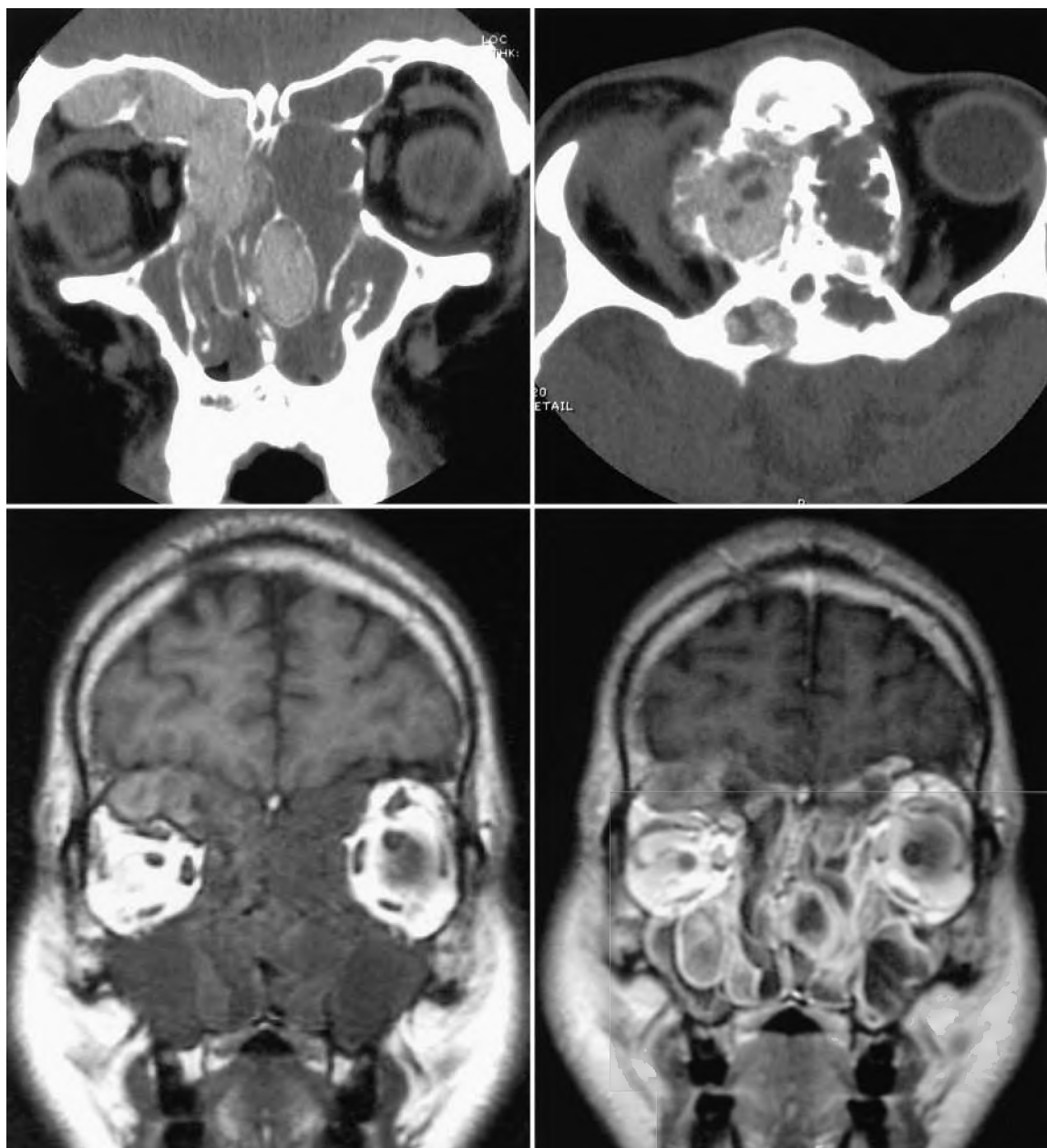

FIG. 1. Case 1. Imaging studies obtained in a 30-year-old man who presented with sinusitis and right eye proptosis. Images reveal allergic fungal pansinusitis, which has eroded the anterior skull base and the right orbit, mimicking a sinonasal malignancy. The fungal debris was removed via a combined transnasal–transmaxillary endoscopic approach and a bifrontal transbasal approach. A transcranial orbitotomy was performed to decompress the right orbit. *Upper Left:* Coronal CT scan. *Upper Right:* Axial CT scan. *Lower Left:* Coronal T₁-weighted MR image. *Lower Right:* Coronal Gd-enhanced T₁-weighted MR image.

headache, nasal congestion, and diplopia and proptosis of the right eye that had worsened during the previous 2 months. On physical examination, the patient had obvious diplopia and proptosis of the right eye. His visual acuity and visual fields were intact. Motor and sensory examinations yielded normal findings. Computerized tomography and MR images revealed polypoid tissue in the nasal cavity and extensive fungal pansinusitis with bone erosion through the anterior skull base and the right orbit (Fig. 1).

The patient underwent an endoscope-assisted craniofa-

cial approach. First, a bifrontal transbasal craniotomy was performed to remove the intracranial portion of the mass. The fungal debris was entirely extradural; it was green and appeared cheeselike. The frontal sinuses were removed and cranialized, and the right orbital roof was decompressed to relieve the proptosis. From below, an endoscopic transnasal and bilateral transmaxillary (Caldwell–Luc) approach was used to remove nasal polyps and fungal material from all the paranasal sinuses. The sinuses were copiously irrigated and a pericranial flap was fashioned and sutured into the

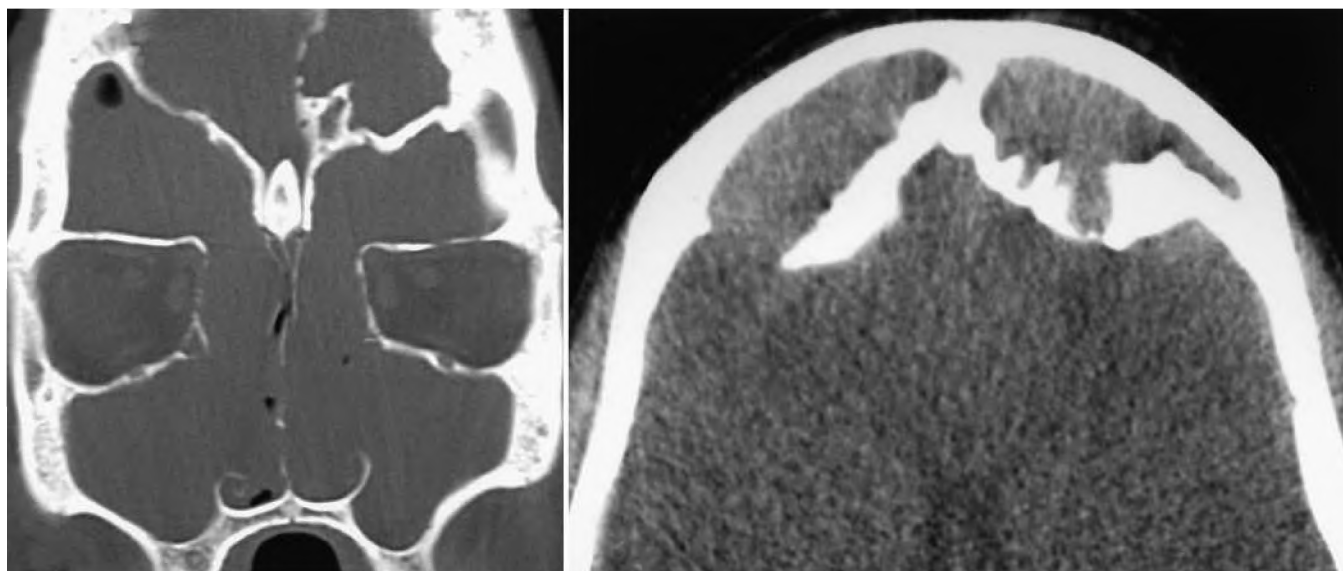

FIG. 2. Case 4. Coronal (left) and axial (right) CT scans obtained in a 42-year-old man who presented with sinusitis, polyps, and nasal obstruction. The images reveal AFS with extensive paranasal sinus involvement extending into the frontal sinus and the adjacent epidural space. Fungal debris was removed entirely through a transnasal endoscopic approach.

base of the dura mater along the anterior skull base. There was no evidence of dural invasion or CSF leak. A lumbar drain placed at the time of operation was removed the next day.

The pathological specimen revealed AFS and microbiological cultures displayed growth of *Aspergillus* species. The patient was discharged on postoperative Day 4 and was given a short course of systemic corticosteroids. He has not shown any evidence of disease recurrence at 2 years after surgery. This case was briefly described in another publication.¹⁸

Case 4

This 42-year-old man presented with chronic sinusitis, nasal polyposis, and nasal obstruction. His neurological examination yielded normal findings. An endoscopic nasal examination revealed a greenish slime that raised suspicions for fungal debris. A CT scan revealed an expansile mass in the paranasal sinuses with extension into the frontal sinuses and erosion of the anterior skull base (Fig. 2).

The patient underwent a transnasal endoscopic approach to remove the allergic fungal mucin. The fungal mass had eroded through the anterior skull base and created a large opening from the frontal sinuses into the nasal cavity. Because of this large opening, the fungal mass was entirely accessible from the transnasal endoscopic approach and a craniotomy was avoided. The lesion was also entirely extradural and there was no evidence of a dural invasion or a CSF leak.

The pathological examination demonstrated AFS and microbiological cultures exhibited growth of *Bipolaris* spp. The patient was discharged on postoperative Day 1 and was given a short course of systemic corticosteroids. At the 6-month follow up, an endoscopic nasal examination revealed well-healed mucous membranes of the ethmoid and frontal sinuses. There was no evidence of recurrent fungal disease at the 3-year follow-up review.

Discussion

Allergic *Aspergillus*-induced sinusitis was first described

TABLE 2
Classification of fungal sinusitis

Type	Clinical Course	Tissue Invasion	Host Immune Status	Role of Fungus	Histopathological Findings
acute fulminant invasive fungal sinusitis	acute	yes	immunocompromised	pathogen	tissue necrosis, angioinvasion
chronic invasive fungal sinusitis	chronic	yes	immunocompromised	pathogen	tissue necrosis, chronic low-grade inflammatory reaction
granulomatous invasive (indolent) fungal sinusitis	chronic	yes	immunocompetent	pathogen	chronic granulomatous tissue reaction, multinucleated giant cells
fungus ball (sinus mycetoma)	chronic	no	immunocompetent	saprophyte	tangled mass of fungal hyphae
allergic fungal sinusitis	chronic	no	immunocompetent, atopic	allergen	allergic mucin rich in eosinophils, Charcot-Leyden crystals

Allergic fungal sinusitis

in 1983 by Katzenstein and coworkers.^{12,13} They reported a series of immunocompetent patients who harbored a non-invasive fungal sinusitis that was histologically identical to allergic bronchopulmonary aspergillosis. The condition was initially thought to be an allergic reaction to *Aspergillus* spp., but since then other causative fungal species have been identified. Thus, the disease is now referred to as AFS.³

Fungal sinusitis is generally classified into one of five distinct clinical entities^{6,7,24,30} based on the host's immune status and the presence or absence of tissue invasion (Table 2). Two are found in patients whose immune systems are compromised: acute fulminant invasive fungal sinusitis, characterized by vascular invasion and tissue necrosis; and chronic invasive fungal sinusitis, characterized by tissue necrosis and a low-grade inflammatory reaction. Three types of fungal sinusitis are found in immunocompetent patients: granulomatous invasive fungal sinusitis, characterized by a chronic granulomatous reaction with fungal invasion limited to the superficial mucosa; fungus ball (sinus mycetoma), characterized by a tangled mass of fungal hyphae with a minimal mucosal reaction; and AFS, characterized by a noninvasive immune hypersensitivity reaction to fungal elements. Allergic fungal sinusitis is the most recently described and the most common form of fungal sinusitis. In our series, all patients were immunocompetent and there was no histological evidence of tissue invasion. It is imperative to differentiate AFS from invasive forms of fungal sinusitis because allergic disease does not need to be treated with radical craniofacial surgery or potentially toxic antifungal medications.^{11,24,36,38}

Clinical Presentation

Allergic fungal sinusitis most commonly affects adolescents and young adults.^{4,8,17,27} The mean age in our series was 25 years. Patients typically present with nasal obstruction and chronic allergic rhinosinusitis that has been refractory to medical management and to multiple sinus surgeries. They may also have a history of asthma, atopic disease, or nasal polyposis. In 90% of patients there are elevated levels of an IgE specific to one or more fungal antigens.²⁸ When the lesions become extensive, they occupy the entire paranasal sinuses and erode through the anterior skull base and lamina papyracea, mimicking malignant sinonasal tumors.^{20,34} Intracranial and orbital extension can produce headache, frontal lobe compression, facial deformity, diplopia, proptosis, and/or visual loss.^{3,5,14,15,20,27,29,35,37} In the present series, there were eight patients in whom the disease displayed intracranial extension and six in whom it displayed intraorbital extension (four of these patients had both intracranial and intraorbital involvement). Proptosis was present in five (83%) of the six patients in whom there was intraorbital extension. Our patient population had a higher rate of intracranial and intraorbital extension of disease than previously reported. This may be due to patient referral patterns associated with our tertiary care medical centers.

Allergic fungal sinusitis should be suspected in any immunocompetent patient who has chronic sinusitis that is refractory to medical management. Young adults with a history of atopy and childhood asthma appear to be at a higher risk. Nasal polyps and a history of greenish brown concretions produced by vigorous nose blowing are common. If proptosis is present, AFS should be considered in the dif-

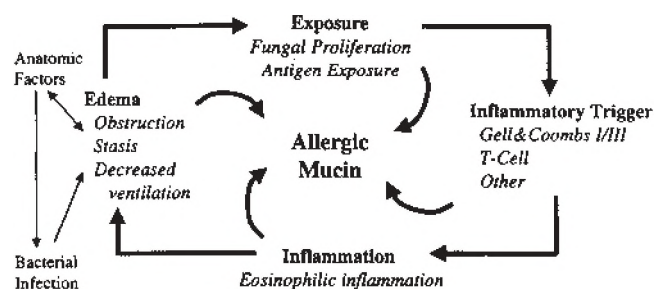

FIG. 3. Chart showing the proposed pathogenesis for the perpetuation of AFS. Multiple factors are involved in this cyclic inflammatory cascade. Modified from Marple BF: Allergic fungal rhinosinusitis: current theories and management strategies. *Laryngoscope* 111 (6):1006–1019, 2001, with permission.

ferential diagnosis.³ The diagnostic criteria of AFS include Type I (IgE-mediated) hypersensitivity, nasal polyposis, characteristic neuroimaging findings, and histological data demonstrating characteristic allergic mucin with fungal forms but without tissue invasion.^{7,19,26}

All patients in our series demonstrated histologically confirmed fungus and culture-positive AFS. There are some cases in which the histological findings are similar to AFS but lack evidence of fungal hyphae; in these cases the disease has been referred to as EMRS.⁸ There is some evidence that supports EMRS as a clinicopathological entity that is distinct from AFS. Patients with EMRS have a higher association with asthma, an increased incidence of aspirin sensitivity, an increased incidence of IgG1 deficiency, and are generally older than patients with AFS. Although two patients in our series were older than 40 years of age, in both there was a positive fungal culture supporting the diagnosis of AFS.

Pathophysiology of AFS

Although the exact pathogenesis of AFS remains unknown, it has been characterized as similar to the pathogenesis of allergic bronchopulmonary aspergillosis.^{23,24,26} It is postulated that ubiquitous fungi become deposited in the sinus and produce Type I (IgE)- and Type III (immune complex)-mediated reactions that trigger an intense eosinophilic inflammatory response. The inflammation leads to sinus obstruction and subsequent stasis and inspissation of allergic mucin. This environment is ideal for proliferation of the fungus, which promotes further antigenic exposure and a host response, producing nasal obstruction and allergic mucin. This results in a vicious cycle of increased sinus mucosal inflammation with drainage obstruction, reduced ventilation, and further increased antigen contact (Fig. 3). As allergic fungal mucin accumulates within an involved paranasal sinus cavity, it begins to resemble and behave similarly to a mucocele. As the “fungocele” expands with time, bone erosion can cause intracranial or intraorbital extension without tissue invasion.²⁸

Initially, *Aspergillus* spp. was presumed to be the suspected organism because of its morphologic similarities on histological examination.¹³ It is now known, however, that the Dematiaceae family of fungi, including the genera of *Bipolaris*, *Curvularia*, *Exserohilum*, *Alternaria*, *Fusarium*,

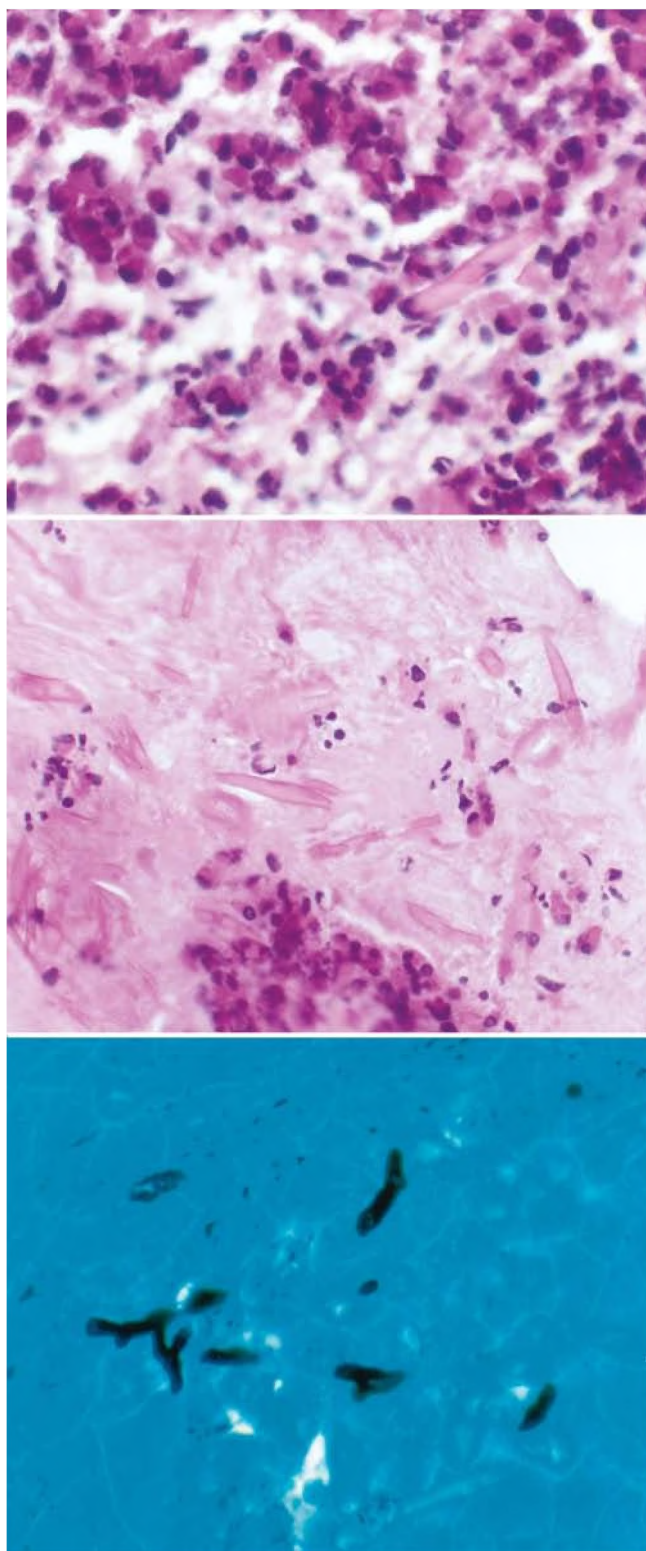

FIG. 4. Photomicrographs of AFS tissue showing allergic mucin that contains abundant, dense, laminated clusters of degenerated eosinophils (upper) and Charcot-Leyden crystals (center). Branching fungal hyphae are also observed (lower). H & E (upper and center) and Gomori methenamine-silver stain; original magnifications $\times 200$.

Helminthosporium, and *Drechslera*, are more commonly associated with AFS.^{14,24,26,28} In our series of AFS, the *Bipolaris* spp. were the predominant fungi cultured. In all but one patient (95%) there was a positive culture from the Dematiaceae family. There was only one case of allergic aspergillus sinusitis. Certain geographic locations have been implicated in the incidence of AFS.^{9,11} The majority of reported cases of AFS have been in temperate regions with relatively high humidity, such as the southeastern portion of the US and the Mississippi basin. The warm and moist climate in these regions may provide an optimal environment for fungal proliferation.

Imaging Characteristics

The imaging findings of AFS are well recognized. Computerized tomography scans commonly demonstrate irregular hyperdense expansile masses involving multiple sinuses (Figs. 1 and 2).^{25,31} With the expansile nature of the accumulating allergic mucin, bone erosion through the anterior skull base and orbital walls can sometimes mimic malignant paranasal sinus tumors.^{14,32,34} Although the appearance of this intracranial or intraorbital extension can be quite remarkable, there is usually no histological evidence of tissue invasion. The fungal elements can also act as a foreign body to induce precipitation of calcium salts, giving the lesion a heterogeneous appearance. On MR images, the high protein and low water concentrations of the allergic fungal mucin result in decreased intensities on T₁- and T₂-weighted images with peripheral enhancement in the surrounding edematous paranasal sinus mucosa (Fig. 1).²⁵ A signal void on T₂-weighted MR images is highly suggestive of fungal debris and is helpful in differentiating a malignant neoplasm from fungal disease.

Histopathological Characteristics

On gross examination, the allergic fungal mucin is brown or dark green and often appears thick and caseous. Microscopically, the histological findings of AFS are identical to those in allergic bronchopulmonary aspergillosis. Fungal hyphae are present within the allergic mucin and consist of degenerated inflammatory cells, lamellated aggregates of eosinophils, calcifications, and Charcot-Leyden crystals (Fig. 4). The hyphae, characterized by septae and acute angle branching, are morphologically similar to *Aspergillus* spp. The fungal hyphae are poorly seen on hematoxylin and eosin preparations and require the application of Gomori methenamine-silver stains for adequate visualization. Unlike the acute fulminant form of fungal sinusitis, there is no histological evidence of vascular or tissue invasion in cases of AFS.

Surgical Management

Successful treatment of AFS requires complete removal of all fungal antigens and a course of systemic corticosteroids for long-term prevention of disease recurrence.^{28,30} Complete extirpation of allergic mucin and fungal debris eliminates the antigen-eliciting factor of the inflammatory response. Surgery also achieves adequate drainage and ventilation of the sinuses. Inadequate sinus drainage allows further exposure to fungal antigens and an ongoing inflammatory response.³⁴

Allergic fungal sinusitis

It is important to remember that, although on neuroimages AFS can exhibit dramatic bone erosion through adjacent anatomical spaces, it is not an invasive fungal disease. In the past, patients were unnecessarily treated with aggressive lateral rhinotomies, facial-degloving approaches, Weber–Fergusson transfacial approaches, and extensive mucosal exenteration. Because AFS is a noninvasive disease, the allergic fungal mucin occupying the sinus cavity can be removed in a blunt fashion while leaving the mucosal lining intact. This can be achieved in most cases by performing minimally invasive endoscopic transnasal approaches. Maxillary sinus disease can be removed via an intranasal antrostomy; however, in rare situations, a sublabial transmaxillary approach (Caldwell–Luc procedure) may be needed to remove the allergic mucin in the maxillary sinus. The majority of the patients in this series (86%) were treated through endoscopic approaches alone, obviating the need for a craniotomy. A transnasal endoscopic approach alone was feasible in five of the eight patients in whom there was intracranial disease because the lesion was extradural and remained in the midline field of endoscopic visualization. Three of the six patients with intraorbital disease were treatable endoscopically because these lesions had eroded through the medial orbital wall and were accessible through the transnasal or transmaxillary routes.

If the intracranial and/or intraorbital extension of AFS are inaccessible from below, a bifrontal transbasal approach may be necessary to achieve total removal of fungal disease and to perform an orbital roof decompression. The three patients in this series who required a craniotomy in addition to an endoscopic approach all harbored intracranial disease that extended laterally across the anterior cranial fossa and intraorbital disease that occupied the superior orbit. These locations were inaccessible through endoscopic transnasal and/or transmaxillary approaches, thus necessitating a transcranial approach from above to remove fungal debris and decompress the orbital roofs.

Our strategy of surgical management allows successful debridement of allergic mucin and fungus without requiring disfiguring facial incisions or extensive facial osteotomies.¹⁸ Because AFS is primarily a disease of the paranasal sinuses, most patients will initially present to an otolaryngologist. If AFS is diagnosed at an early stage before extensive intracranial and/or intraorbital involvement, the majority of patients can be surgically treated endoscopically. Only a few patients will require a craniotomy for complete fungal extirpation.

Adjuvant Medical Therapy

The concomitant use of systemic corticosteroid medications has been advocated as a means of suppressing the immunological reaction to the persisting fungal antigen as well as a means of controlling the underlying allergic rhinitis.^{6,10,23,24,26,28,29} The optimal dosing regimen and duration of therapy have yet to be determined. Twenty patients in our series received a short course of corticosteroids postoperatively. There have been no cases of disease recurrence after a mean follow-up period of 9 years. The postoperative administration of intranasal corticosteroids and nasal saline irrigations may also be beneficial.^{6,26} Our patients have been followed up by their otolaryngologists for periodic examinations and nasal irrigations.

Long-term systemic or local antifungal therapy can produce toxic and deleterious side effects and is not recommended in the absence of histological evidence of tissue invasion.^{3,14,24} One patient (Case 7) in our series received a short course of intravenous amphotericin B without any systemic complications. This was the first patient in our surgical experience who was treated before we gained a better knowledge of the disease. We now routinely treat patients with a short course of corticosteroids. The use of immunotherapy to downregulate the production of fungus-specific IgE and to decrease the inflammatory response appears promising.^{16,21,22}

Although some physicians have argued against the use of adjunctive antifungal therapy in patients with AFS,^{4,21,24} there are some reports that support its use in severe cases of recurrent AFS after surgical debridement and corticosteroid therapy.^{1,2,16} Postoperative recurrences usually appear after the patient has been weaned from corticosteroid therapy. Topical or systemic antifungal medications may reduce the rate of recurrence by theoretically decreasing the fungal antigen loads and, thereby, preventing subsequent hypersensitivity reactions. The use of itraconazole has been reported to treat recurrent AFS successfully with minimal side effects.^{1,33}

Conclusions

Allergic fungal sinusitis is a unique form of fungal disease that may mimic anterior skull base and paranasal sinus tumors. Although AFS can appear “invasive” on neuroimages, there is no histological evidence of tissue invasion. A cranial base team approach of neurosurgeons and otolaryngologists is recommended. Most cases can be successfully managed with minimally invasive endoscopic techniques; a craniotomy may be indicated if there is extensive intracranial involvement that is inaccessible from below.

References

- Andes D, Proctor R, Bush RK, et al: Report of successful prolonged antifungal therapy for refractory allergic fungal sinusitis. *Clin Infect Dis* 31:202–204, 2000
- Bent JP III, Kuhn FA: Antifungal activity against allergic fungal sinusitis organisms. *Laryngoscope* 106:1331–1334, 1996
- Carter KD, Graham SM, Carpenter KM: Ophthalmic manifestations of allergic fungal sinusitis. *Am J Ophthalmol* 127:189–195, 1999
- Corey JP: Allergic fungal sinusitis. *Otolaryngol Clin North Am* 25:225–230, 1992
- Daghistani KJ, Jamal TS, Zaher S, et al: Allergic aspergillus sinusitis with proptosis. *J Laryngol Otol* 106:799–803, 1992
- deShazo RD, Chapin K, Swain RE: Fungal sinusitis. *N Engl J Med* 337:254–259, 1997
- deShazo RD, Swain RE: Diagnostic criteria for allergic fungal sinusitis. *J Allergy Clin Immunol* 96:24–35, 1995
- Ferguson BJ: Eosinophilic mucin rhinosinusitis: a distinct clinicopathological entity. *Laryngoscope* 110:799–813, 2000
- Ferguson BJ, Barnes L, Bernstein JM, et al: Geographic variation in allergic fungal rhinosinusitis. *Otolaryngol Clin North Am* 33:441–449, 2000
- Hamilos DL: Chronic sinusitis. *J Allergy Clin Immunol* 106:213–227, 2000
- Houser SM, Corey JP: Allergic fungal rhinosinusitis: pathophysiology, epidemiology, and diagnosis. *Otolaryngol Clin North Am* 33:399–409, 2000

12. Katzenstein AL, Sale SR, Greenberger PA: Allergic Aspergillus sinusitis: a newly recognized form of sinusitis. **J Allergy Clin Immunol** 72:89–93, 1983
13. Katzenstein AL, Sale SR, Greenberger PA: Pathologic findings in allergic aspergillus sinusitis. A newly recognized form of sinusitis. **Am J Surg Pathol** 7:439–443, 1983
14. Kinsella JB, Rassekh CH, Bradfield JL, et al: Allergic fungal sinusitis with cranial base erosion. **Head Neck** 18:211–217, 1996
15. Klapper SR, Lee AG, Patrinely JR, et al: Orbital involvement in allergic fungal sinusitis. **Ophthalmology** 104:2094–2100, 1997
16. Kuhn FA, Javer AR: Allergic fungal rhinosinusitis: perioperative management, prevention of recurrence, and role of steroids and antifungal agents. **Otolaryngol Clin North Am** 33:419–433, 2000
17. Kupferberg SB, Bent JP: Allergic fungal sinusitis in the pediatric population. **Arch Otolaryngol Head Neck Surg** 122:1381–1384, 1996
18. Liu JK, Decker D, Schaefer SD, et al: Zones of approach for craniofacial resection: minimizing facial incisions for resection of anterior cranial base and paranasal sinus tumors. **Neurosurgery** 53:1126–1137, 2003
19. Loury MC, Leopold DA, Schaefer SD: Allergic Aspergillus sinusitis. **Arch Otolaryngol Head Neck Surg** 119:1042–1043, 1993 (Letter)
20. Lydiatt WM, Sobba-Higley A, Huerter JV Jr, et al: Allergic fungal sinusitis with intracranial extension and frontal lobe symptoms: a case report. **Ear Nose Throat J** 73:402–404, 1994
21. Mabry RL, Mabry CS: Allergic fungal sinusitis: the role of immunotherapy. **Otolaryngol Clin North Am** 33:433–440, 2000
22. Mabry RL, Marple BF, Mabry CS: Outcomes after discontinuing immunotherapy for allergic fungal sinusitis. **Otolaryngol Head Neck Surg** 122:104–106, 2000
23. Manning SC, Holman M: Further evidence for allergic pathophysiology in allergic fungal sinusitis. **Laryngoscope** 108:1485–1496, 1998
24. Manning SC, Mabry RL, Schaefer SD, et al: Evidence of IgE-mediated hypersensitivity in allergic fungal sinusitis. **Laryngoscope** 103:717–721, 1993
25. Manning SC, Merkel M, Kriesel K, et al: Computed tomography and magnetic resonance diagnosis of allergic fungal sinusitis. **Laryngoscope** 107:170–176, 1997
26. Manning SC, Schaefer SD, Close LG, et al: Culture-positive allergic fungal sinusitis. **Arch Otolaryngol Head Neck Surg** 117:174–178, 1991
27. Manning SC, Vuitch F, Weinberg AG, et al: Allergic aspergillosis: a newly recognized form of sinusitis in the pediatric population. **Laryngoscope** 99:681–685, 1989
28. Marple BF: Allergic fungal rhinosinusitis: current theories and management strategies. **Laryngoscope** 111:1006–1019, 2001
29. Marple BF: Allergic fungal rhinosinusitis: surgical management. **Otolaryngol Clin North Am** 33:409–419, 2000
30. Morpeth JF, Rupp NT, Dolen WK, et al: Fungal sinusitis: an update. **Ann Allergy Asthma Immunol** 76:128–140, 1996
31. Mukherji SK, Figueroa RE, Ginsberg LE, et al: Allergic fungal sinusitis: CT findings. **Radiology** 207:417–422, 1998
32. Nussenbaum B, Marple BF, Schwade ND: Characteristics of bony erosion in allergic fungal rhinosinusitis. **Otolaryngol Head Neck Surg** 124:150–154, 2001
33. Rains BM III, Mineck CW: Treatment of allergic fungal sinusitis with high-dose itraconazole. **Am J Rhinol** 17:1–8, 2003
34. Robson JM, Hogan PG, Benn RA, et al: Allergic fungal sinusitis presenting as a paranasal sinus tumour. **Aust NZ J Med** 19:351–353, 1989
35. Rupa V, Jacob M, Mathews MS: Atopy, proptosis, and nasal polyposis. Allergic fungal sinusitis with proptosis. **Postgrad Med J** 77:343, 350–352, 2001
36. Serrano E, Percodani J, Uro-Coste E, et al: Value of investigation in the diagnosis of allergic fungal rhinosinusitis: results of a prospective study. **J Laryngol Otol** 115:184–189, 2001
37. Tsimikas S, Hollingsworth HM, Nash G: Aspergillus brain abscess complicating allergic Aspergillus sinusitis. **J Allergy Clin Immunol** 94:264–267, 1994
38. Waxman JE, Spector JG, Sale SR, et al: Allergic Aspergillus sinusitis: concepts in diagnosis and treatment of new clinical entity. **Laryngoscope** 97:261–266, 1987

Manuscript received September 4, 2003.

Accepted in final form January 13, 2004.

Address reprint requests to: William T. Couldwell, M.D., Ph.D., Department of Neurosurgery, University of Utah School of Medicine, 30 North 1900 East, Suite 3B409, Salt Lake City, Utah 84132. email: william.couldwell@hsc.utah.edu.